Extracorporeal life support as rescue therapy in severe bronchiectasis with Kartagener's syndrome

Riddhi Kundu¹, Ajeet Singh¹, Priyankar Kumar Datta¹, Ashish Shrivastava¹, Shrikanth Srinivasan^{1,2}

¹Department of Critical Care Medicine, Manipal Hospitals, New Delhi, India ²Manipal Hospitals, New Delhi, India

Dear Editor,

Recent years have seen increasing interest in the use of extracorporeal life support (ECLS) in the context of acute hypercapnic respiratory failure due to near-fatal asthma and chronic obstructive pulmonary disease [1, 2]. We describe a case of ECLS use as a rescue measure in a patient with infective exacerbation of chronic bronchiectasis (Kartagener's syndrome).

A 43-year-old man was admitted with complaints of fever associated with chills and rigor for 10 days, cough with purulent expectoration for one week, with worsening shortness of breath for 2 days preceding admission. His medical history was significant for bronchiectasis, sinusitis, and complete situs inversus as part of Kartagener's syndrome. He had recovered from COVID-19-related pneumonia one year before the current admission.

He was conscious and oriented at the time of admission but severely tachypneic, using accessory muscles of respiration, and he had a silent chest on auscultation. Hypercarbia and hypoxia were worsening despite continuous nebulization with bronchodilators, O₂ support, steroids, and other supportive therapy. After a brief trial of non-invasive ventilation (NIV), the patient was intubated on arrival to the intensive care unit due to further CO, cumulation, progressive drowsiness, and impending respiratory arrest. Severe bronchospasm, refractory to nebulization, steroids, magnesium, and aminophylline infusion persisted. Copious amounts of purulent secretions were present, requiring frequent suctioning. Chest radiograph showed patchy non-homogeneous opacities (Figure 1). Post intubation his airway pressures remained extremely high (ACMV mode, TV 400 mL, PEEP 5, RR 18 min⁻¹, FiO₂ 0.6, P_{peak} around 60-70 cm H₂O, compliance 24-28 mL cm⁻¹ H₂O⁻¹, resistance 22-24 cm H₂O L⁻¹ s⁻¹). He started developing haemodynamic instability requiring dual vasopressor support (norepinephrine 0.35 µg kg⁻¹ min⁻¹ and vasopressin 2.4 IU h⁻¹) despite optimizing ventilatory settings for severe expiratory flow limitation. He was started on an intravenous ketamine infusion, to no avail, after which he was given inhaled sevoflurane therapy because of persistent refractory spasms. Despite all the supportive

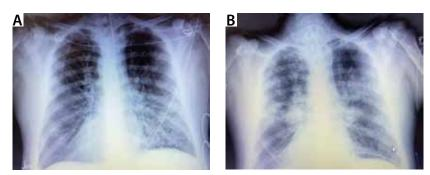

FIGURE 1. Chest radiograph pre- (A) and post (B) extracorporeal life support (ECLS) cannulation

Anaesthesiol Intensive Ther 2022; 54, 4: 334–338

Received: 24.11.2021, accepted: 07.04.2022



Parameters On ICU		D1	D2		D5	D10	
	admission		Pre-ECLS	Post-ECLS		Pre-DC	Post-DC
Fi0 ₂	1.0	0.5	0.6	0.4	0.4	0.4	0.4
рН	7.09	7.14	7.14	7.35	7.40	7.35	7.38
pCO ₂	125	110	111	66	56	71	68
p0 ₂	210	59	80	79.5	31	64	65
HCO ₃ ⁻	36	-	35.8	40	31	38	42
BE	6.5	7.9	7.4	10.5	6.4	9.1	9.8
Lactate	0.8	1.5	1.6	1.2	0.7	0.7	0.5

TABLE 1. Arterial blood gas values during ICU stay

 $\mathsf{BE}-\mathsf{base}\ \mathsf{excess}, \mathsf{D}-\mathsf{days}\ \mathsf{since}\ \mathsf{ICU}\ \mathsf{admission}, \ \mathsf{ECLS}-\mathsf{extracorporeal}\ \mathsf{life}\ \mathsf{support}, \ \mathsf{DC}-\mathsf{decannulation}.$

TABLE 2. Laboratory values during ICU stay

Parameters	D1	D2	D5	D10	D15
Hb, g%	10.8	11.2	9.3	8.1	9.3
TLC per cm ³	18 210	38 830	31 990	16 640	14 400
DLC, %	N84 M11 L3 E0.1	_	N88 L6.6	-	-
Platelets per mm ³	3.29	3.69	2.24	2.37	3.69
Urea, mg%	16	22	35	22	16
Creatinine, mg%	0.53	1.85	0.67	0.40	0.37
Na ⁺ , mEq L ⁻¹	140	139	144	140	138
K ⁺ , mEq L ⁻¹	4.8	5.3	4.9	4.6	4.4
Phosphate, mg dL ⁻¹	4.0	3.0	4.2	3.0	2.6
Ca ²⁺ , mg dL ⁻¹	9.0	7.8	7.8	7.9	8.7
PCT, ng mL ^{−1}	0.97	_	47.04	1.43	-
D-dimer, mg L ⁻¹ FEU	-	3.6	_	_	-

Hb – haemoglobin, TLC – total leucocyte count, DLC – differential leucocyte count, D – days since ICU admission, N – neutrophil, M – monocyte, L – lymphocyte, E – eosinophil

therapy for relieving spasm, reducing secretions, and causing bronchodilation, the patient's condition continued to deteriorate, and his haemodynamic condition remained unstable (probably secondary to the severe air trapping). His blood gases showed severe respiratory acidosis with hypoxaemia, while his laboratory results showed an elevated white cell count (Tables 1 and 2). After discussion with his family, it was decided to initiate VV-ECMO therapy as a rescue measure to reduce the adverse effect of air trapping on blood pressure, reduce the ventilatory requirements, and allow for the infection and bronchospasm to resolve (Figure 2).

The pros and cons of VV-ECMO therapy including the need for anticoagulation, adverse effects including bleeding, risk of prolonged therapy, and lack of resolution due to the pre-existing structural lung damage and congenital condition (ciliary dysmotility) were explained to the family in detail. He underwent VV ECMO cannulation (Maguet Rotaflow, right femoral-right jugular configuration, 25 Fr drainage, and 20 Fr return cannula). The initial ECLS settings were as follows: 3000 rpm, pump blood flow of 4 litres per minute (Lpm), and sweep gas of 8 Lpm. Anticoagulation with unfractionated heparin was titrated to ACT values. Following the commencement of ECLS, his respiratory acidosis was gradually corrected over the next 24 hours. Arterial blood gases were performed post commencement of ECLS, 30 minutes after any change in sweep gas flow, and every 6 hours for the first 24 hours, targeting a PaCO, reduction of less than 50% in the first 24 hours of ECLS initiation from the pre-ECLS pCO₂ of 111 mmHg (Table 1). Subsequent sweep gas titrations were based on the ability to achieve better CO₂ removal following resolution of pneumonia and bronchospasm.

ECLS allowed ultraprotective mechanical ventilation (ACMV mode, FiO₂ 0.4, tidal volume 300 mL, PEEP 8, RR 12 breaths min⁻¹, I: E ratio 1: 3), and he was weaned off the vasopressor medications over the next 24 hours. His endotracheal aspirate cultures grew MDR Klebsiella pneumonia, and antibiotic therapy was modified accordingly. He underwent percutaneous tracheostomy due to significant neuromuscular weakness and anticipated prolonged ventilation and difficulty in clearing secretions. He was decannulated on day 9 of ECLS support. He was gradually weaned off the ventilator by day 15 of the ICU stay and transferred to the internal medicine ward. He was discharged home on day 24. A follow-up HRCT chest was performed, which showed bilateral bronchiectatic changes along with multifocal patchy areas of confluent alveolar densities/centrilobular nodules in bilateral lung fields (Figure 3).

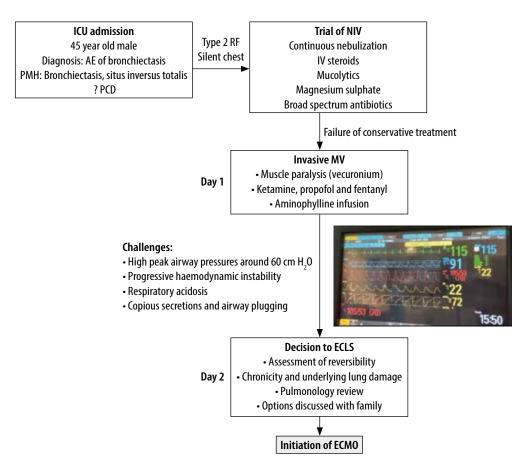

FIGURE 2. Flow chart depicting the course from admission to the decision to implement extracorporeal life support (ECLS)

DISCUSSION

Patients with severe bronchiectasis in the intensive care unit tend to have poorer outcomes with advanced age, lower premorbid activity index, and inotropic support being important determinants of mortality [3, 4]. The management of the above case presented us with unique challenges (Table 3). The initial management of acute exacerbation of his pre-existing bronchiectasis was on conventional

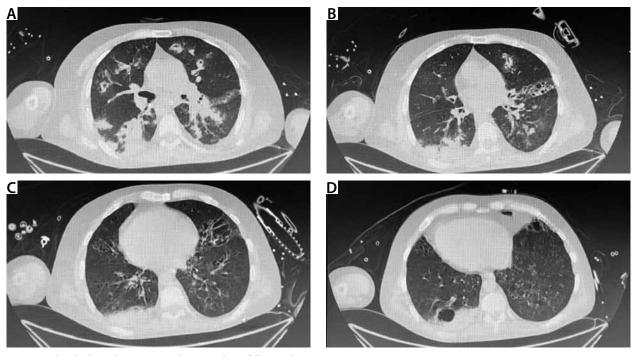

FIGURE 3. Chest high-resolution computed tomography on follow-up day 12

lines [5, 6]. He had severe wheezing and copious purulent sputum production on admission, which necessitated the use of aggressive bronchodilator therapies, mucolytics, anti-inflammatory drugs, and broad-spectrum antibiotics. A trial of NIV may prove beneficial in such patients and was tried but eventually escalated to invasive ventilation following signs of impending respiratory arrest [7].

Invasive ventilation, however, proved to be extremely challenging due to severe expiratory flow limitation, dynamic hyperinflation, and air trapping. Delivery of 4-6 mL kg⁻¹ tidal volume needed peak pressures ranging from 60 to 70 cm H₂O. In addition to deep sedation, ketamine infusion and inhaled sevoflurane were tried given the beneficial effects on bronchodilatation, improving expiratory flow rate and gas exchange [8, 9]. However, copious purulent sputum production seemed to be a significant deterrent as episodes of severe spasm with fluctuation in oxygenation levels relapsed. Secondarily, his haemodynamic parameters continued to worsen secondary to severe air trapping, respiratory acidosis, and high ventilating pressures and consequent right ventricular pressure overload.

The decision to offer ECLS as a rescue measure was based on a review of his recent chest scans and agreement between the treating intensivist and pulmonologist regarding the possible reversibility of his underlying disease process once his pneumonia was adequately treated. ECCO₂R (extracorporeal carbon dioxide removal) may be an ideal technique in such cases due to the smaller priming volume and lower extracorporeal blood flow [10]. We chose ECMO due to the non-availability of ECCO₂R in our setup. The challenges of ECLS cannulation in a patient with possibly altered vascular anatomy due to situs inversus cannot be overemphasized. However, in this case, the right internal jugular vein central catheter seemed to follow a straight course to the heart, which allowed us to use the same vein for placement of the return cannula. Rajab et al. [11]

Challenges in patient management	Our approach		
Severe expiratory flow limitation	Bronchodilators, steroids, magnesium, and as first-line Ketamine and inhaled sevoflurane as the second line Escalation to ECLS when conventional measures failed		
Copious purulent sputum	Initial empiric broad-spectrum antibiotic therapy Modification according to cultures mucolytics Chest physiotherapy Bronchoscopic airway clearance		
Altered vascular anatomy (situs inversus)	Using previous images to guide cannulation Use of real-time ECHO guidance Modified ECHO windows to confirm guidewire location before cannulation		
Optimizing mechanical ventilation targets	Low respiratory rate Preventing auto-PEEP and DHI Targeting normalization of pH		
ECLS targets	Gradual correction of hypercarbia Prevent injurious MV Accepting hypercarbia with targets to normalize pH Anticoagulation titrated to aPTT		
Significant neuromuscular weakness	Intensive physiotherapy Teaching airway clearance techniques during tracheostomy decannulation		

TABLE 3. Challenges in patient management

PEEP - positive end expiratory pressure, DHI - dynamic hyperinflation, aPTT activated partial thromboplastin time

similarly described the use of the right internal jugular vein for ECLS cannulation in a patient with dextrocardia.

Timely initiation of ECLS obviated the harmful effects of invasive mechanical ventilation with lower peak pressures and respiratory rate, decreased air trapping, and improved gas exchange parameters, and thereby reduced the adverse effect of high ventilatory pressures and air trapping and hypercarbia and respiratory acidosis on the right heart. The patient's haemodynamic parameters continued to improve, allowing for withdrawal of vasopressor support within 24 hours. ECLS has been used successfully in patients with obstructive airway disease to avoid invasive ventilation and to facilitate weaning, and it has shown beneficial effects on haemodynamic parameters due to resolution of air trapping and acidosis [12-14]. The PaCO, was gradually decreased in the initial 24 hours of ECLS with frequent blood gas monitoring and titration of sweep gas flow given the hazards of overly rapid correction [15]. We encountered a relatively long ECLS run of 9 days, due to the longer time needed for resolution of pneumonia

and bronchospasm, similarly to a report by Brodie *et al*. [16].

The management of MDR pneumonia, however, continued to be challenging, requiring clearance of secretions by repeated bronchoscopy, intense chest physiotherapy and broad-spectrum inhaled, and intravenous antibiotic therapy. He was assessed every 24 hours for the feasibility of weaning from ECMO (day 5 of ECLS support onwards) with a drop in sweep gas and adjustment of ventilatory support once we felt that his pneumonia was showing signs of resolution.

Our experience highlights the potential role of ECLS in a complex patient with an infective exacerbation of chronic bronchiectasis with severe flow limitation. While ECLS would not be the first-line therapy, it could prove to be lifesaving if instituted judiciously and following the failure of conventional mechanical ventilation and supportive measures to achieve physiological homeostasis.

ACKNOWLEDGEMENTS

- 1. Financial support and sponsorship: none.
- 2. Conflicts of interests: none.

REFERENCES

- Morales-Quinteros L, Del Sorbo L, Artigas A. Extracorporeal carbon dioxide removal for acute hypercapnic respiratory failure. Ann Intensive Care 2019; 9: 79. doi: 10.1186/s13613-019-0551-6.
- Alessandri F, Pugliese F, Mascia L, Ranieri MV. Intermittent extracorporeal CO2 removal in chronic obstructive pulmonary disease patients: a fiction or an option. Curr Opin Crit Care 2018; 24: 29-34. doi: 10.1097/MCC.000000000000471.
- Alzeer AH, Masood M, Basha SJ, Shaik SA. Survival of bronchiectatic patients with respiratory failure in ICU. BMC Pulm Med 2007; 7: 17. doi: 10.1186/1471-2466-7-17.
- Navaratnam V, Muirhead CR, Hubbard RB, De Soyza A. Critical care admission trends and outcomes in individuals with bronchiectasis in the UK. QJM 2016; 109: 523-526. doi: 10.1093/qjmed/hcv206.
- Polverino E, Goeminne PC, McDonnell MJ, et al. European Respiratory Society guidelines for the management of adult bronchiectasis. Eur Respir J 2017; 50: 1700629. doi: 10.1183/13993003.00629-2017.
- O'Donnell AE. Medical management of bronchiectasis. J Thorac Dis 2018; 10 (S28): S3428-3435. doi: 10.21037/jtd.2018.09.39.

- Tiwari P, Hadda V, Khan M, Khilnani G. Noninvasive ventilation for acute respiratory failure due to noncystic fibrosis bronchiectasis. Indian J Crit Care Med 2018; 22: 326-331. doi: 10.4103/ ijccm.IJCCM_474_17.
- Agrawal A, Goyal S. Ketamine in status asthmaticus: a review. Indian J Crit Care Med 2013; 17: 154-161. doi: 10.4103/0972-5229.117048.
- Schutte D, Zwitserloot AM, Houmes R, de Hoog M, Draaisma JM, Lemson J. Sevoflurane therapy for life-threatening asthma in children. Br J Anaesth 2013; 111: 967-970. doi: 10.1093/bja/aet257.
- Morris AH. Exciting new ECMO technology awaits compelling scientific evidence for widespread use in adults with respiratory failure. Intensive Care Med 2012; 38: 186-188. doi: 10.1007/s00134-011-2440-9.
- Rajab TK, Kim T, Keller S, Mallidi H. Management of a young patient with dextrocardia, atrial septal defect, and Eisenmenger syndrome with venous-venous extracorporeal membrane oxygenation and heart-lung transplantation. J Card Surg 2019; 34: 1114-1116. doi: 10.1111/jocs.14168.
- 12. Del Sorbo L, Pisani L, Filippini C, et al. Extracorporeal CO2 removal in hypercapnic patients at risk of noninvasive ventilation failure: a matched cohort study with historical control. Crit Care

Med 2015; 43: 120-127. doi: 10.1097/CCM.000000 0000000607.

- Abrams DC, Brenner K, Burkart KM, et al. Pilot study of extracorporeal carbon dioxide removal to facilitate extubation and ambulation in exacerbations of chronic obstructive pulmonary disease. Annals Am Thorac Soc 2013; 10: 307-314. doi: 10.1513/AnnalsATS.201301-021OC.
- De Rosa S, Golino G, Ronco C. Extracorporeal carbon dioxide removal in heart-beating donor with acute severe asthma: a case report. Respir Med Case Rep 2020; 29: 101010. doi: 10.1016/ j.rmcr.2020.101010.
- Cavayas YA, Munshi L, Del Sorbo L, Fan E. The early change in PaCO2 after extracorporeal membrane oxygenation initiation is associated with neurological complications. Am J Respir Crit Care Med 2020; 201: 1525-1535. doi: 10.1164/ rccm.202001-0023OC.
- Brenner K, Abrams DC, Agerstrand CL, Brodie D. Extracorporeal carbon dioxide removal for refractory status asthmaticus: experience in distinct exacerbation phenotypes. Perfusion 2014; 29: 26-28. doi: 10.1177/0267659113494964.